

Undiagnosed Schizencephaly Presenting as Breakthrough Seizures

John Coacci, DO
Peter Viccellio, MD

Stony Brook Medicine, Department of Emergency Medicine, Stony Brook, New York

Section Editor: Austin Smith, MD

Submission history: Submitted May 2, 2024; Revision received June 25, 2024; Accepted June 25, 2024

Electronically published August 16, 2024

Full text available through open access at http://escholarship.org/uc/uciem_cpem

DOI: 10.5811/cpcem.20922

Case Presentation: A 19-year-old male presented for evaluation of breakthrough seizures after inability to refill his medication following recent immigration from Haiti. Previously, the patient had never received neuroimaging due to financial constraints and resource scarcity. Computed tomography and magnetic resonance imaging obtained in the emergency department was significant for large right frontoparietal open-lip schizencephaly with mass effect, a rare congenital neurologic disorder previously undiagnosed in this patient with intractable epilepsy.

Discussion: Schizencephaly is a rare congenital neurodevelopmental disorder, which has diverse presentations ranging from intractable epilepsy to variable degrees of neurocognitive dysfunction. Treatment is generally focused on seizure management and rehabilitation. Furthermore, emergency physicians must be cognizant of patients with social determinants of health, which may have formerly prevented thorough evaluation and aid in appropriate treatment of these patients. [Clin Pract Cases Emerg Med. 2024;8(4):377–378.]

Keywords: *schizencephaly; epilepsy; seizure; neurology; neurosurgery.*

CASE PRESENTATION

A 19-year-old male presented for evaluation of breakthrough seizures after inability to refill his medication following recent immigration from Haiti. He had previously been diagnosed with an unspecified seizure disorder and prescribed diazepam daily. Neuroimaging was never obtained due to financial constraints and resource scarcity. Computed tomography revealed large right frontoparietal open-lip schizencephaly with right-to-left midline shift (Image A). Additional anomalies included absence of the septum pellucidum and communication of the lateral ventricles. Subsequent magnetic resonance imaging elucidated areas of gray-white matter heterotopia and polymicrogyria, and partial fusion of the fornix concerning for lobar holoprosencephaly (Image B).

The patient was admitted to the neurology service, where video electroencephalogram revealed bihemispheric dysfunction with epileptogenic potential from the left temporal region. The patient was started on an appropriate anti-epileptic regimen and given neurosurgery referral to discuss elective ventriculoperitoneal shunt placement.

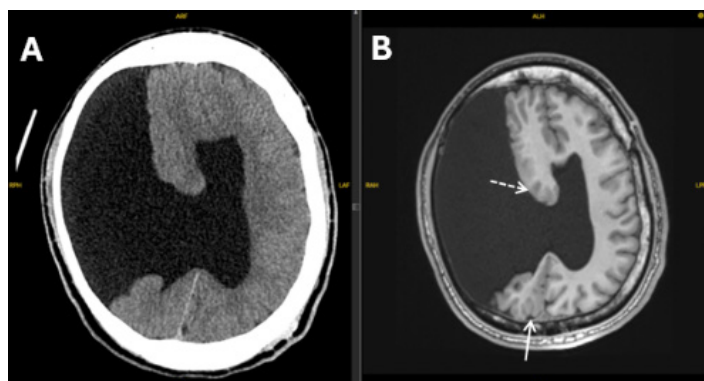

Image. (A) Large right frontoparietal open-lip schizencephaly demonstrated on non-contrast computed tomography. (B) T1-weighted non-contrast magnetic resonance imaging demonstrates heterotopic gray matter (dashed arrow) and polymicrogyria (solid arrow).

DISCUSSION

Schizencephaly is a rare congenital disorder characterized by the presence of a cleft in the cerebral hemisphere lined with heterotrophic gray matter, extending

from the surface of the pia mater to the lateral ventricles. “Closed-lip” (type I) schizencephaly contains clefts that do not communicate with the ventricular system, while “open-lip” (type II) schizencephaly contains clefts that communicate with the ventricular system. The incidence is estimated at 1.54/100,000 live births.¹⁻⁴ Patients may present with intractable epilepsy and varying degrees of neurocognitive dysfunction.^{1,3} Associated congenital anomalies may include agenesis of the corpus callosum or septum pellucidum.^{1,5} Treatment is targeted toward rehabilitation and seizure management. Surgery, including shunt placement, is indicated in cases of increased intracranial pressure secondary to hydrocephalus.^{4,5}

For patients with schizencephaly, early diagnosis and treatment can aid in attaining better neurodevelopmental outcomes.⁴ Physicians must be cognizant of patients with social determinants of health, which may have impeded the ability to obtain thorough diagnostic evaluation, and aid in obtaining appropriate treatment resources.

The authors attest that their institution requires neither Institutional Review Board approval, nor patient consent for publication of this case report. Documentation on file.

Address for Correspondence: John Coacci, MD, Stony Brook Medicine, Department of Emergency Medicine, 101 Nicolls Rd, Stony Brook, NY 11794. Email: john.coacci@stonybrookmedicine.edu.

Conflicts of Interest: By the CPC-EM article submission agreement, all authors are required to disclose all affiliations, funding sources and financial or management relationships that could be perceived as potential sources of bias. The authors disclosed none.

Copyright: © 2024 Coacci et al. This is an open access article distributed in accordance with the terms of the Creative Commons Attribution (CC BY 4.0) License. See: <http://creativecommons.org/licenses/by/4.0/>

CPC-EM Capsule

What do we already know about this clinical entity?

Schizencephaly is a rare neurodevelopmental disorder often presenting as intractable seizures and varying degrees of neurocognitive delay.

What is the major impact of the image(s)?

In this patient with an established seizure disorder who previously could not obtain neuroimaging, computed tomography revealed large, right open-lip schizencephaly.

How might this improve emergency medicine practice?

Emergency physicians must be cognizant of social determinants of health when evaluating patients, as some may have experienced significant barriers to proper care.

REFERENCES

1. Braga VL, da Costa MDS, Riera R, et al. Schizencephaly: a review of 734 patients. *Pediatr Neurol.* Oct 2018;87:23-9.
2. Halabuda A, Klasa L, Kwiatkowski S, et al. Schizencephaly-diagnostics and clinical dilemmas. *Childs Nerv Syst.* 2015;31(4):551-6.
3. Hung PC, Wang HS, Chou ML, et al. Schizencephaly in children: a single medical center retrospective study. *Pediatr Neonatol.* 2018;59(6):573-80.
4. Kopyta I, Skrzypek M, Raczkiwicz D, et al. Epilepsy in paediatric patients with schizencephaly. *Ann Agric Environ Med.* 2020;27(2):279-83.
5. Packard AM, Miller VS, Delgado MR. Schizencephaly: correlations of clinical and radiologic features. *Neurology.* 1997;48:1427-34.