

The Aortomesenteric Angle as an Aid in Diagnosing Superior Mesenteric Artery Syndrome

Kathleen E. Kane, MD*[†]
Andrew L. Koons, DO[†]

*University of South Florida Morsani College of Medicine, Tampa, Florida
[†]Lehigh Valley Hospital-Muhlenberg, Department of Emergency Medicine, Allentown, Pennsylvania

Section Editor: Rick A. McPheeters, DO

Submission history: Submitted April 20, 2016; Revision received December 22, 2016; Accepted December 27, 2016

Electronically published March 16, 2017

Full text available through open access at http://escholarship.org/uc/uciem_cpem

DOI: 10.5811/cpcem.2016.12.30676

[Clin Pract Cases Emerg Med. 2017;1(2):140–141.]

CASE REPORT

We present a case of a 22-year-old female with a history of intravenous drug abuse and homelessness presenting with four days of vomiting and abdominal pain. She noted significant weight loss in the preceding weeks; this was surmised to be secondary to increased drug usage. Examination revealed a diffusely tender but non-peritoneal abdomen. Computed tomography (CT) demonstrated duodenal obstruction with findings consistent with superior mesenteric artery (SMA) syndrome, which presents as high intestinal obstruction. While SMA syndrome can present due to medical conditions such as achalasia, it may also be seen in malnutrition related to substance abuse.

DISCUSSION

Symptoms are caused by duodenal compression by the narrow angle of the SMA pressing against the posterior structures. The narrow angle of the SMA is due to lack of fat surrounding the vessel.¹ When paired with appropriate clinical suspicion, diagnosis of SMA syndrome is facilitated by measurement of the angle between the aorta and the SMA by CT or ultrasonography (US). Aortomesenteric (AOM) angles less than 22 to 28 degrees with an AOM distance between 2-8mm are strongly suggestive of SMA syndrome in the correct patient setting (see Image).²⁻⁵ The normal AOM angle is between 45 and 60 degrees, and the normal AOM distance is between 10-20mm.^{6,7} As these values drop, the likelihood of SMA syndrome increases. When paired with any one symptom of SMA syndrome (postprandial epigastric pain, anorexia, vomiting, weight loss), the cutoff of 22 degrees has a sensitivity of 42.8% and specificity of 100%; the cutoff of 8mm has a sensitivity and specificity of 100%.⁵ These values can be obtained from a CT or US. Our patient's CT showed an AOM angle of 21 degrees and AOM distance of 4mm, helping confirm her diagnosis. Treatment is aimed at improving nutrition and treating the underlying cause of weight loss.



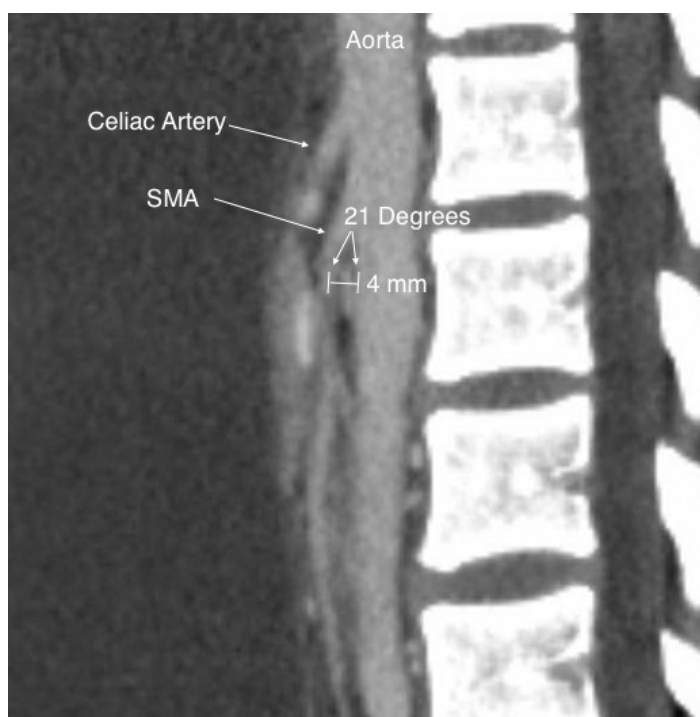

Image. Angle between the aorta and the superior mesenteric artery (SMA) in patient with SMA syndrome.

Address for Correspondence: Kathleen E. Kane, MD, Lehigh Valley Hospital-Muhlenberg, 5th floor, EM Residency Suite, 2545 Schoenersville Road, Bethlehem, PA 18107. Email: katekane831@gmail.com.

Conflicts of Interest: By the *CPC-EM* article submission agreement, all authors are required to disclose all affiliations, funding sources and financial or management relationships that could be perceived as potential sources of bias. The authors disclosed none.

Copyright: © 2017 Kane et al. This is an open access article distributed in accordance with the terms of the Creative Commons Attribution (CC BY 4.0) License. See: <http://creativecommons.org/licenses/by/4.0/>

REFERENCES

1. Ozkurt H, Cenker MM, Bas N, et al. Measurement of the distance and angle between the aorta and superior mesenteric artery: normal values in different BMI categories. *Surg Radiol Anat.* 2007;29(7):595-9.
2. Agrawal GA, Johnson PT, Fishman EK. Multidetector row CT of superior mesenteric artery syndrome. *J Clin Gastroenterol.* 2007;41(1):62-5.
3. Raman SP, Neyman EG, Horton KM, et al. Superior mesenteric artery syndrome: spectrum of CT findings with multiplanar reconstructions and 3-D imaging. *Abdom Imaging.* 2012;37(6):1079-88.
4. Unal B, Aktaş A, Kemal G, et al. Superior mesenteric artery syndrome: CT and ultrasonography findings. *Diagn Interv Radiol.* 2005;11(2):90-5.
5. Superior Mesenteric Artery Syndrome. EBSCO host, DynaMed Web site. Available at: <http://web.a.ebscohost.com/dynamed/detail?vid=2&sid=7c1fe2ab-a1c3-442b-b516-a0144b3cd0ba%40sessionmgr4010&hid=4212&bdata=JnNpdGU9ZHluYW1lZC1saXZlJnNjb3BIPXNpdGU%3d#AN=114160&db=dme>. Accessed Sept 12, 2015.
6. Kothari TH, Machnicki S, Kurtz L. Superior mesenteric artery syndrome. *Can J Gastroenterol.* 2011;25(11):599–600.
7. Ranschaert, E and Weerakkody Y. Superior mesenteric artery syndrome. Radiopaedia.org. Available at: <https://radiopaedia.org/articles/superior-mesenteric-artery-syndrome>. Accessed Sept 12, 2015.